A Rare Case of Skene's Gland Abscess in Adolescence

Philip Chung

¹Logan Hospital, Metro South Health, Queensland, Australia



Background

Skene's glands are located on the distal urethral floor and homologs of the prostate gland, derived from the urogenital sinus. The incidence of skene cysts ranges from 1 in 2000-7000. There are few case reports for this under-recognised condition. As such, the gold-standard for clinical workup and management remains

Case

HISTORY

13yo girl

- 1/52 worsening vulval pain, left labial swelling, subjective fevers
- Denies discharge/bleeding/trauma/injury/shaving hx
- No nausea/vomiting/urinary/bowel symptoms

PMx: Nil. Wt 56kg.

SURGx: Marsupialisation of Left Bartholin's Cyst Dec '20

O&G: Menarche Oct '20, not sexually active

INVESTIGATIONS

- Hb 122 WCC 13 CRP 11
- Urine no growth

EXAMINATION

• 30mm ovoid cystic mass, left labial minora/majora swelling, oedematous, erythematous, tender

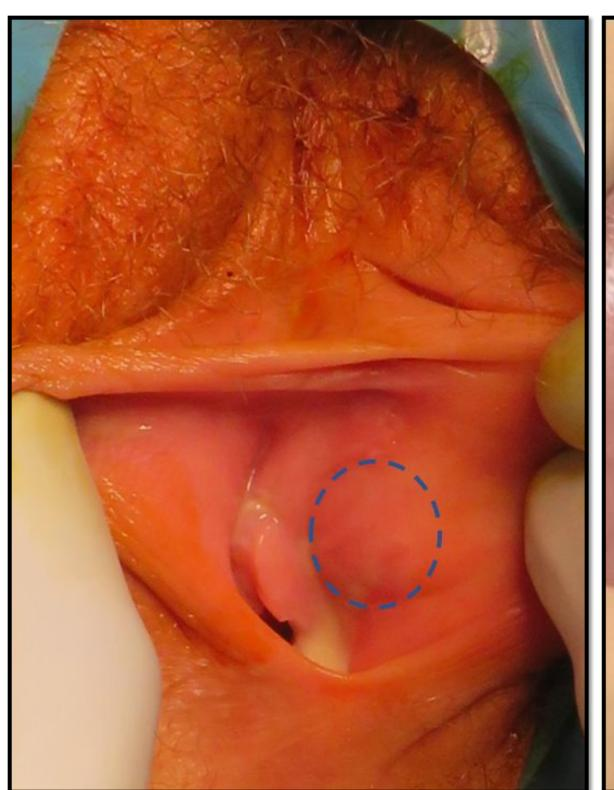

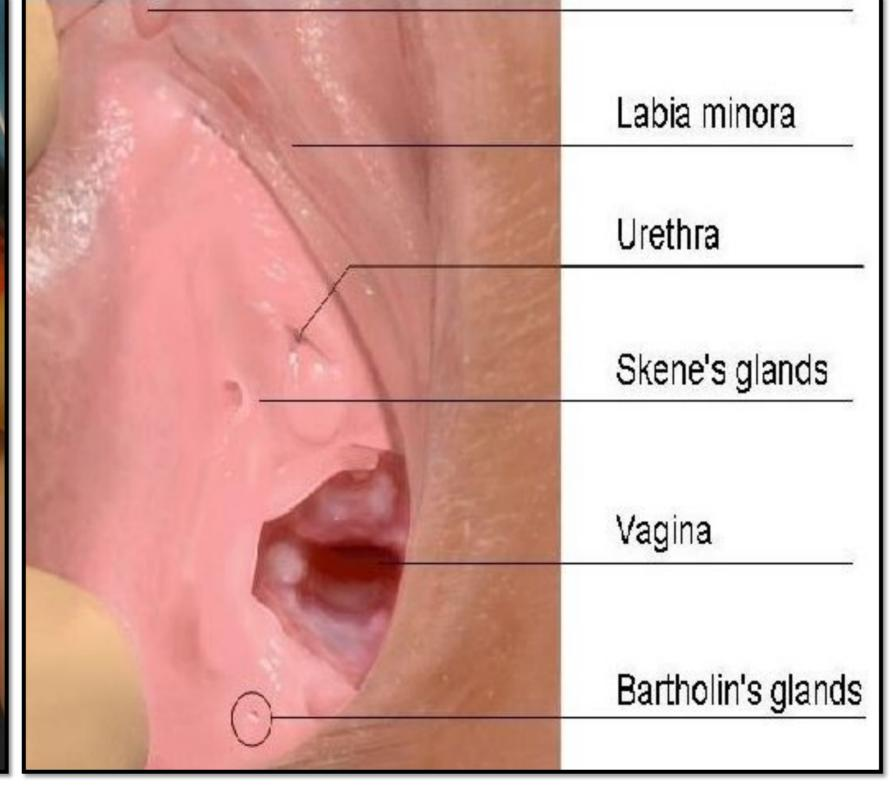



Case (cont.)

MANAGEMENT

- IV antibiotics
- Spontaneous rupture and drainage of pus from left anterior upper paraurethral abscess
- Vaginoscopy NAD, IDC inserted
- Discharged on day 2 post-op on PO antibiotics

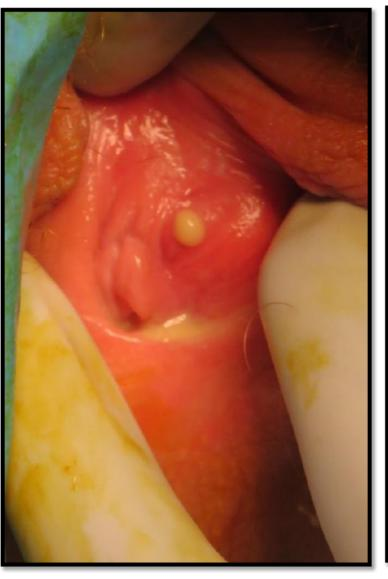

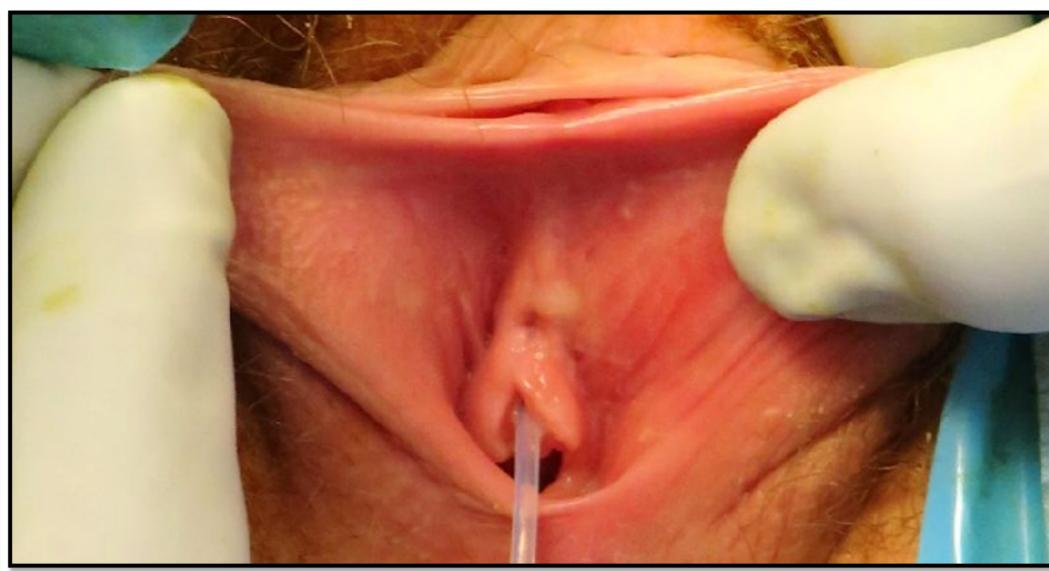

- Swab no growth
- Follow-up MRI no paraurethral lesion, periurethral and peri-vaginal soft tissue within normal limits.
- Referred to Paediatric Adolescent Gynaecology

Discussion

Skene's glands were first discovered in 1880. The aetiology of its cysts/abscesses remains

The aetiology of its cysts/abscesses remains unknown; hypotheses include oestrogen exposure, obstruction and inflammation of the duct, dislocation of the urothelium.[1] Skene's glands secrete mucoid material with sexual stimulation.

Differential diagnoses for inter-labial masses in adolescent girls include the following:

- Prolapsed ectopic ureterocele
- Prolapsed urethra
- Urethral diverticulum
- Bartholin's duct cyst

Patients with skene's gland abscesses may experience irritative urinary symptoms such as urgency, frequency, dysurathral fibrasis

Periurethral fibrosis

• Epidermal inclusion cyst
Treatment options vary, depending on surgeon preference:

- IV antibiotics alone (conservative management)
- Fine Needle Aspiration
- Surgical excision, incision & drainage
- Marsupialisation

There is insufficient evidence to support one treatment option over another, however conservative management should always be considered first line.[3]

REFERENCES

- 1. Johnson CT, Millard SE, Wang MH, et. al. Prenatal diagnosis of a paraurethral cyst. J Pediatr Urol 2013; 9: pp. e91-e93.
- 2. Yayla D, Demitas G, Tagci S, Karabulut B, Tugrul Tiryaki H. Paraurethral Skene's cyst case in puberty. *Journal of Pediatric Surgery Case Reports*. 2021;68. doi:10.1016/j.epsc.2021.101788
- 3. Shah SR, Biggs GY, Rosenblum N, Nitti VW. Surgical management of Skene's gland abscess/infection: a contemporary series. *International urogynecology journal*. 2012;23(2):159-164. doi:10.1007/s00192-011-1488-y

DISCLOSURE: No conflicts of interest to declare